Lower Limb - Regions

Posterior View

Anterior View

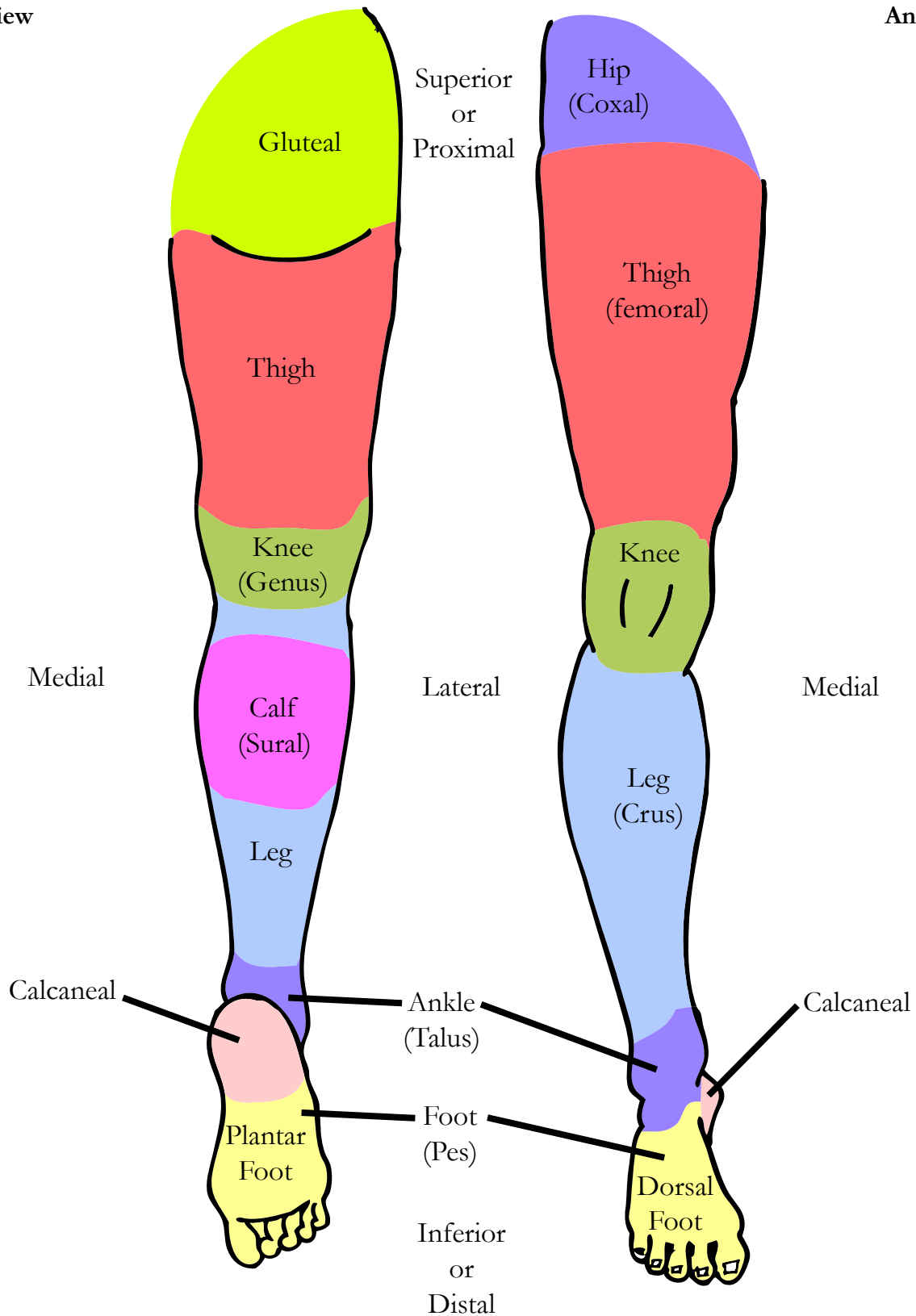

Surfaces - Lower Limb

Posterior View
& Surfaces



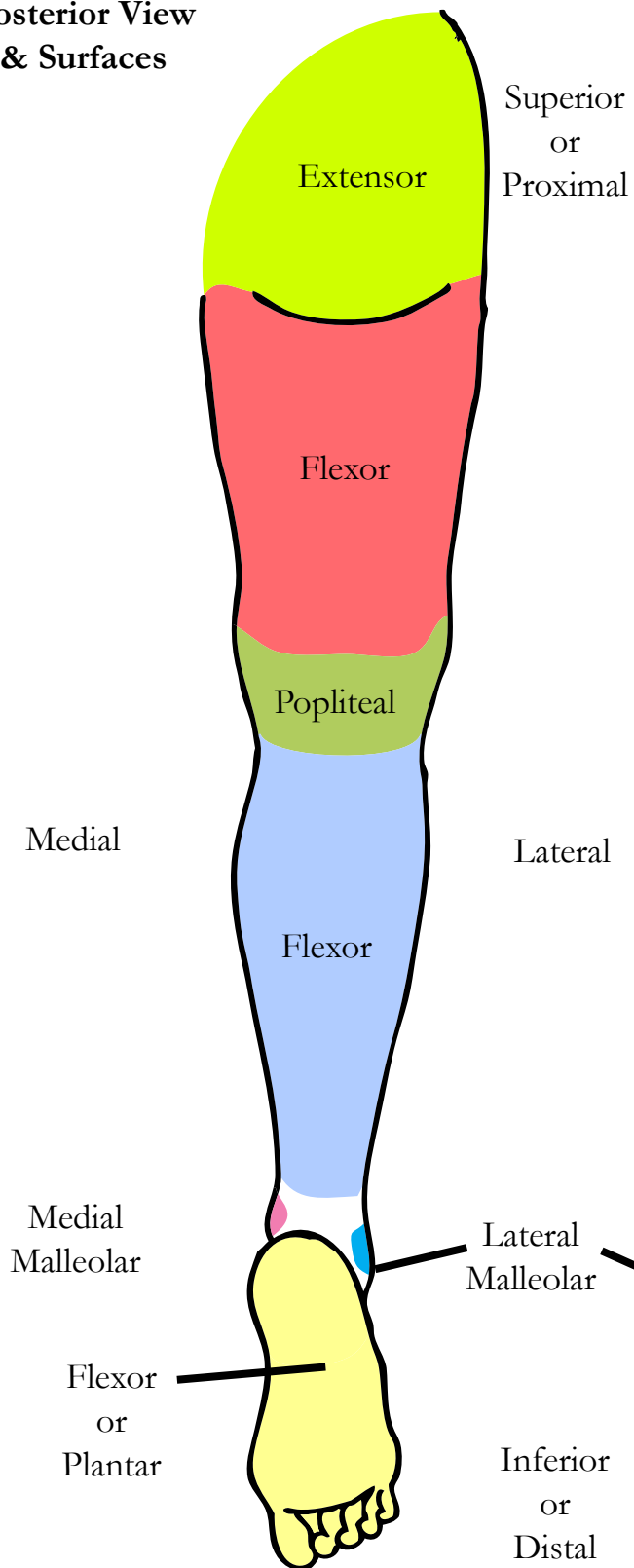

Anterior View
& Surfaces

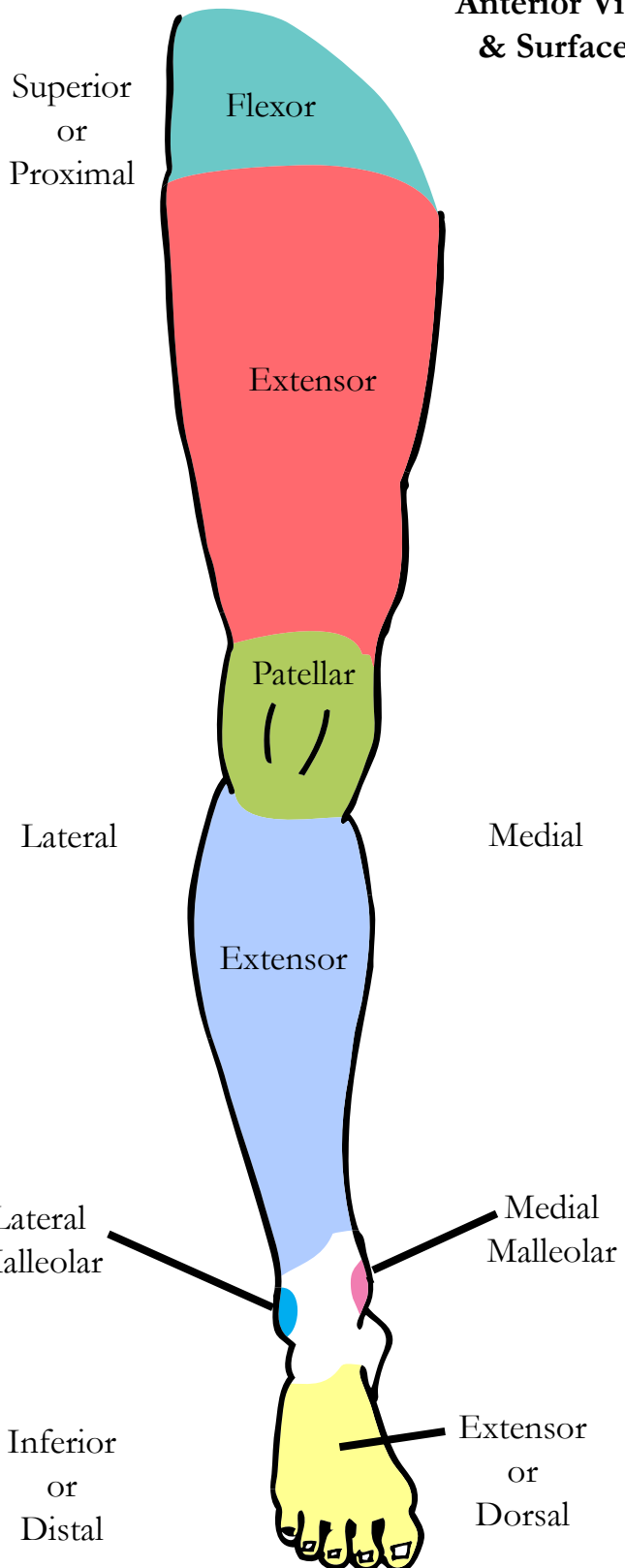

Joint Motions

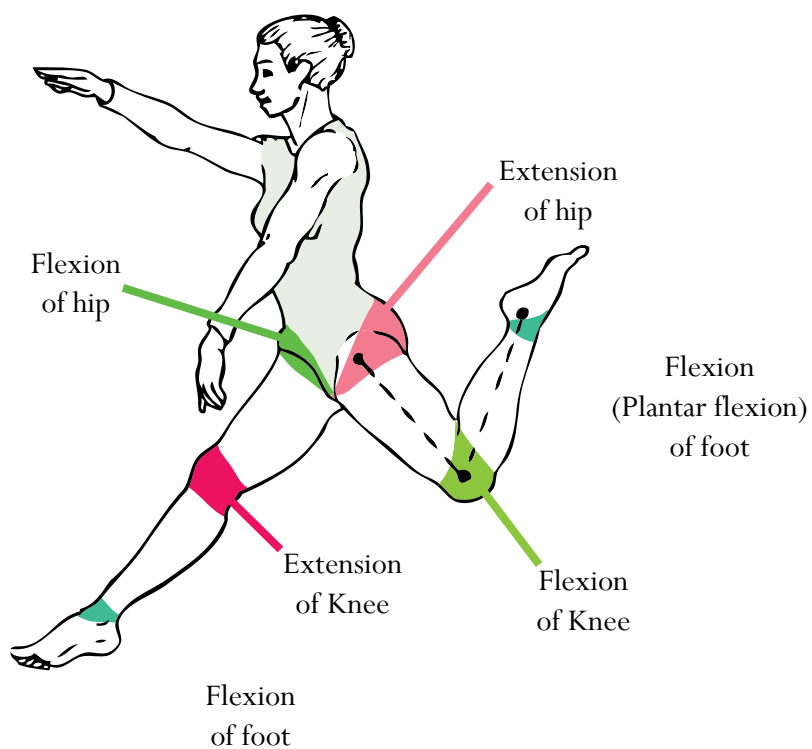

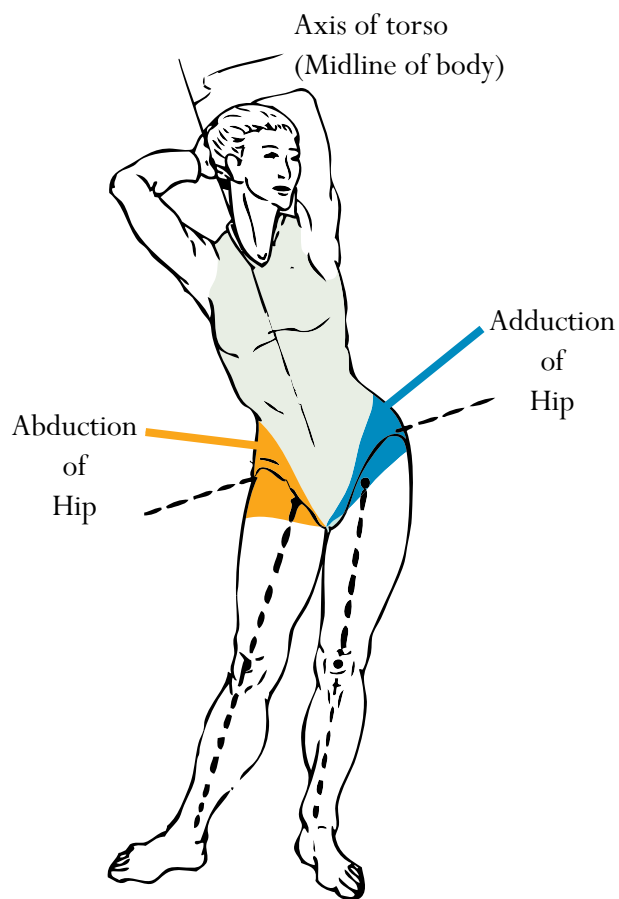

Associated Muscle Structures

Tendon with sheath



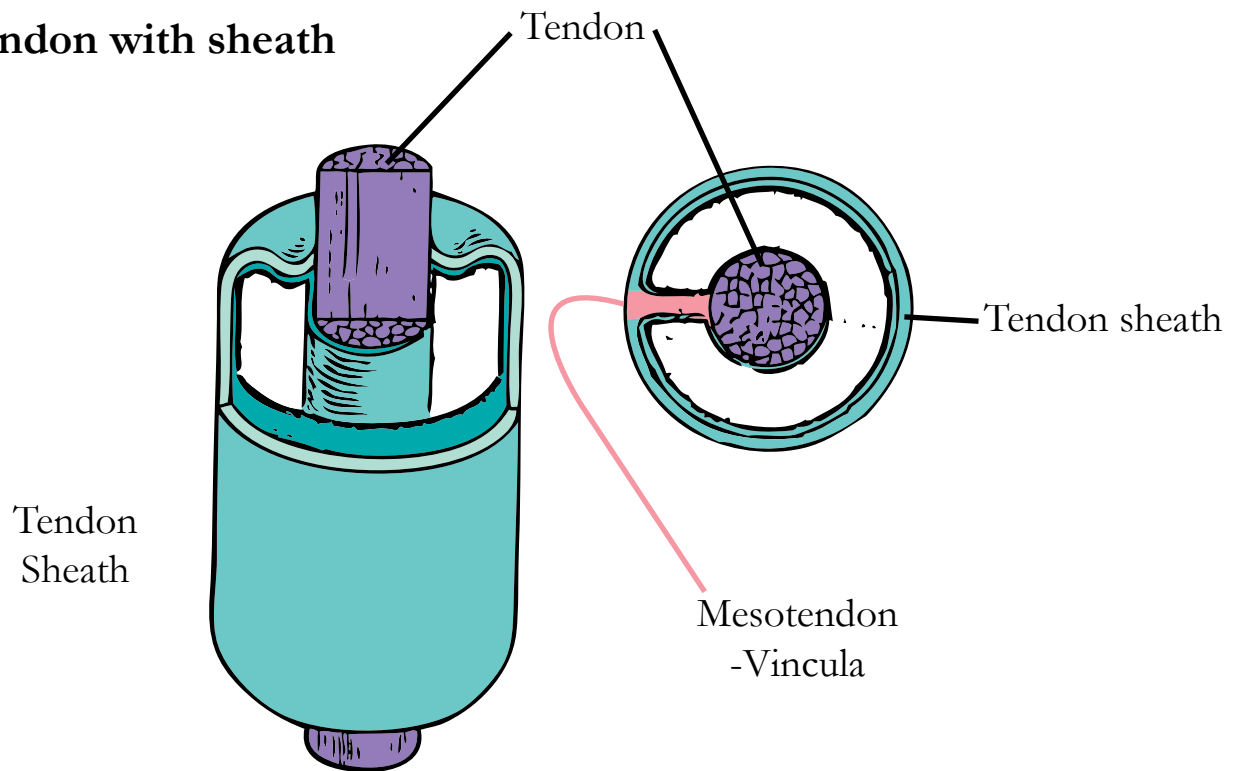

Tendon without sheath



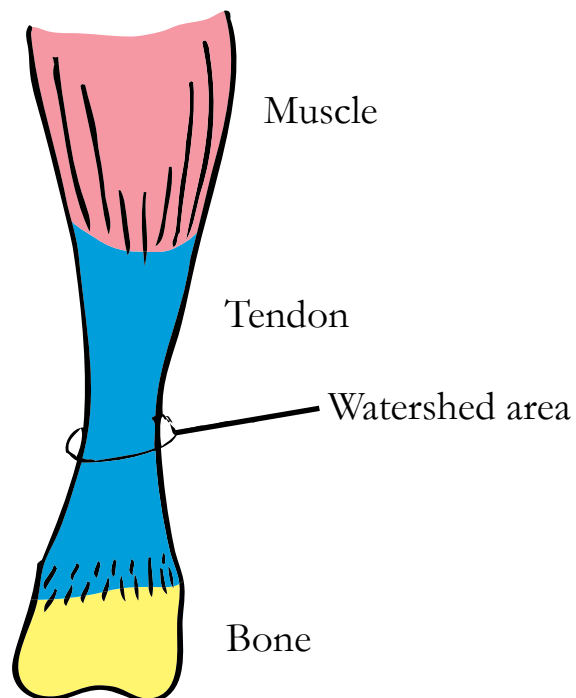

Central Nervous Sytem

